ACETABULAR IMPINGEMENT SYNDROME

FEMOROACETABULAR IMPINGEMENT (FAI) SYNDROME



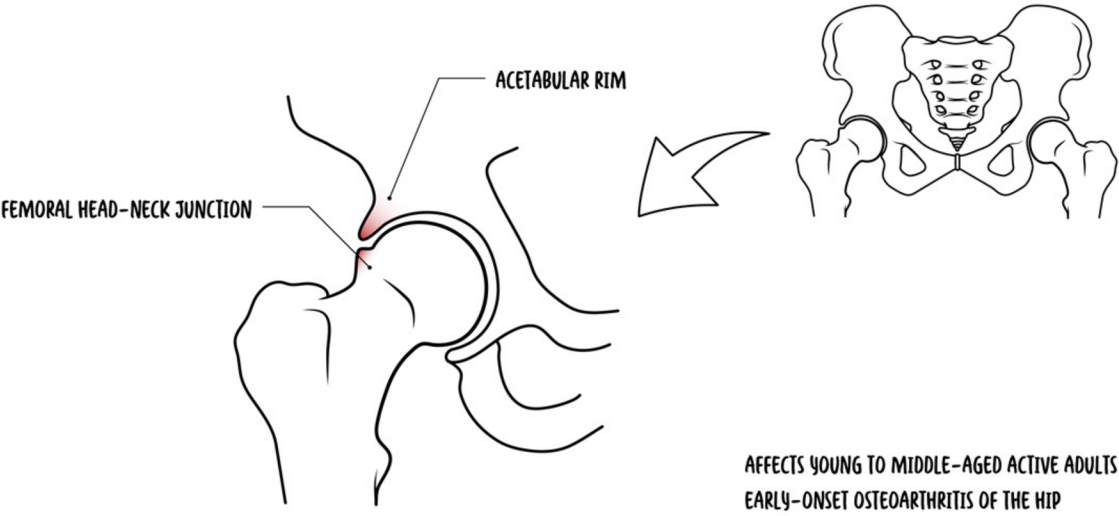

CLINICAL PRESENTATION



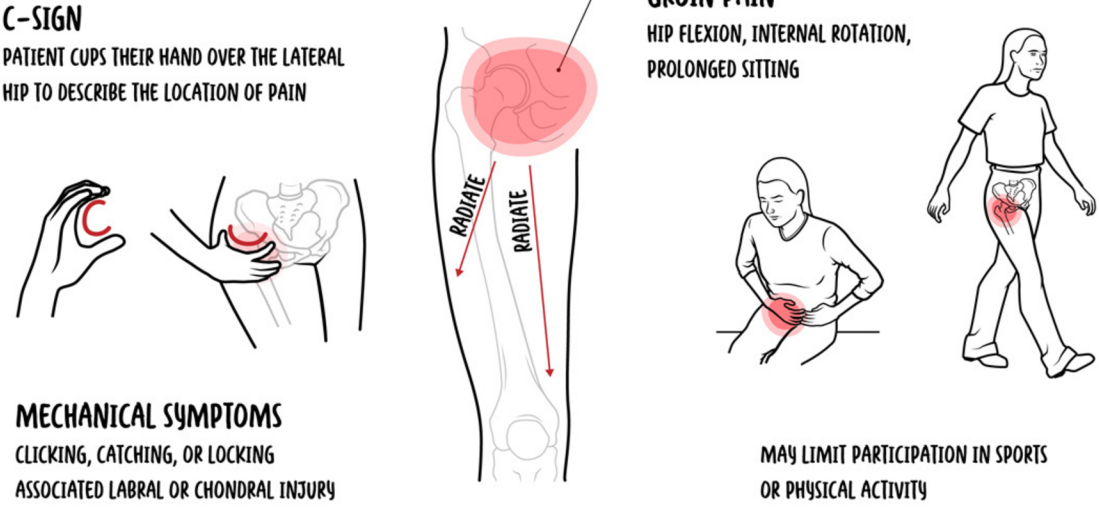

PATHOPHYSIOLOGY



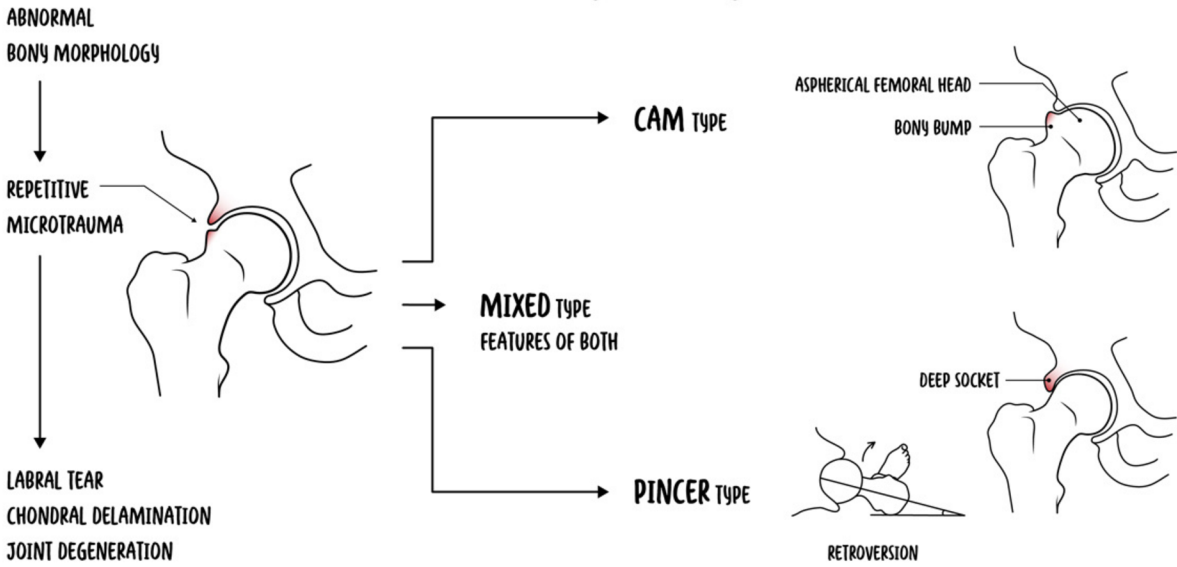

DIAGNOSIS | EXAMINATION



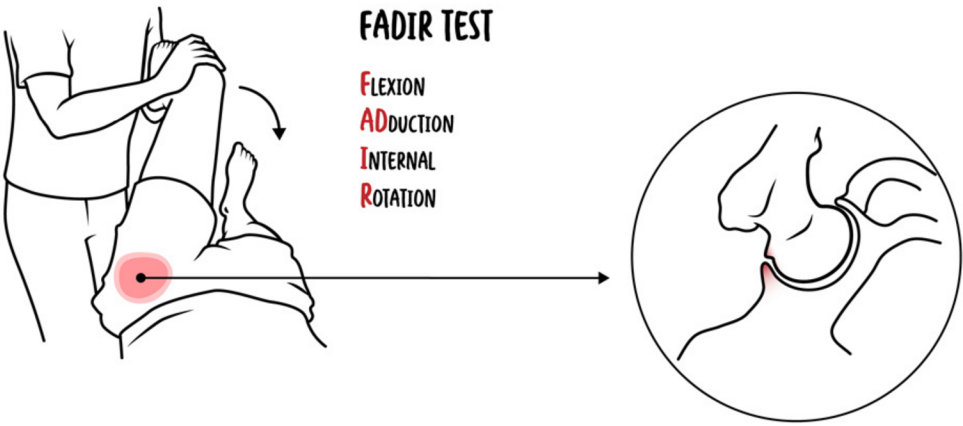

DIAGNOSIS | IMAGING

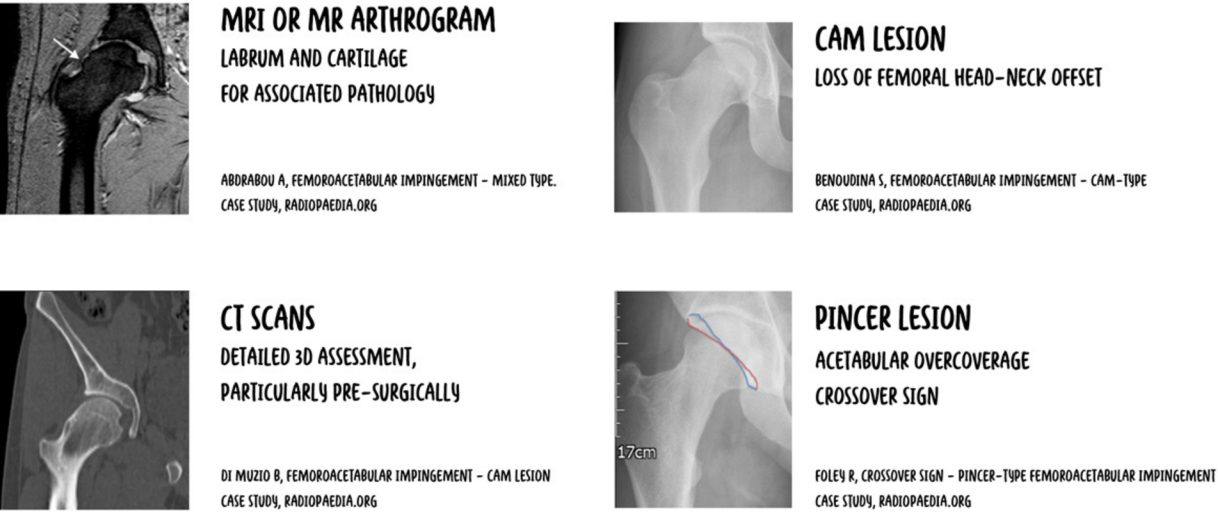

DIFFERENTIAL DIAGNOSIS



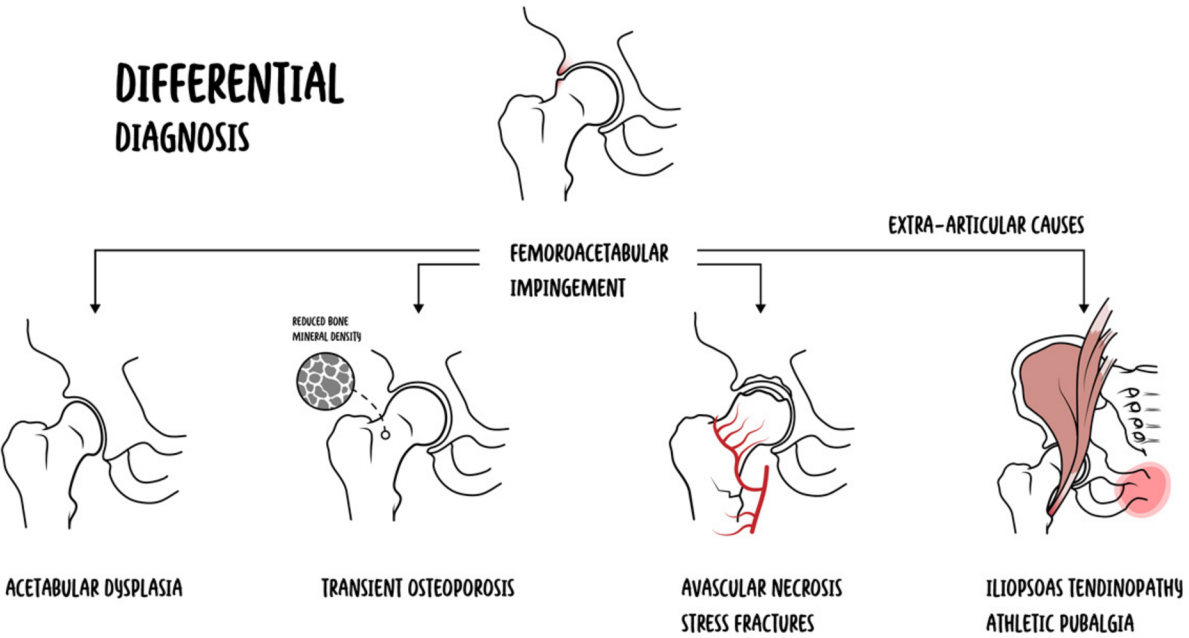

MANAGEMENT

NON-SURGICAL



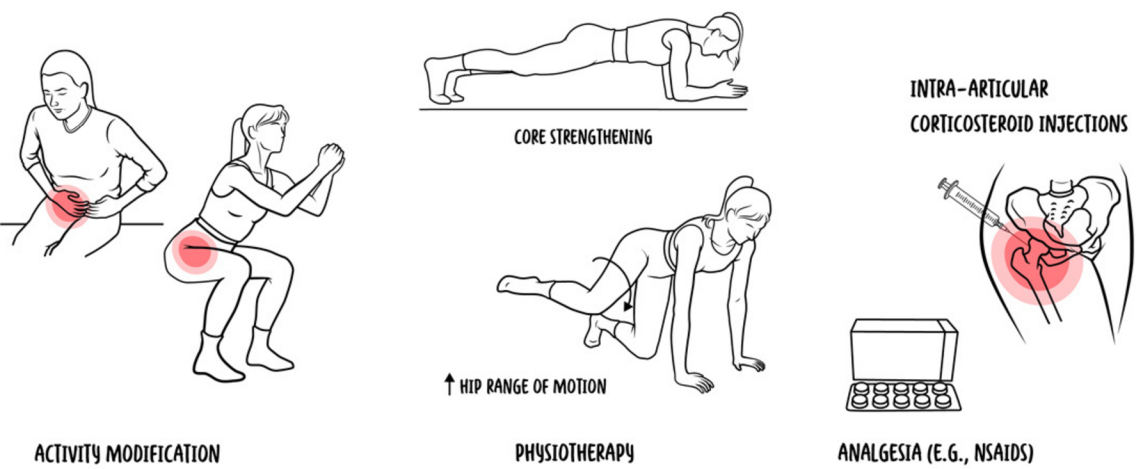

MANAGEMENT

SURGICAL

