NECK

CONTAINING
BLOOD VESSELS, NERVES,
MUSCLES, GLANDS,
AND LYMPH NODES

TRIANGULAR REGIONS

ESSENTIAL FOR CLINICAL EXAMINATION,
SURGICAL PROCEDURES



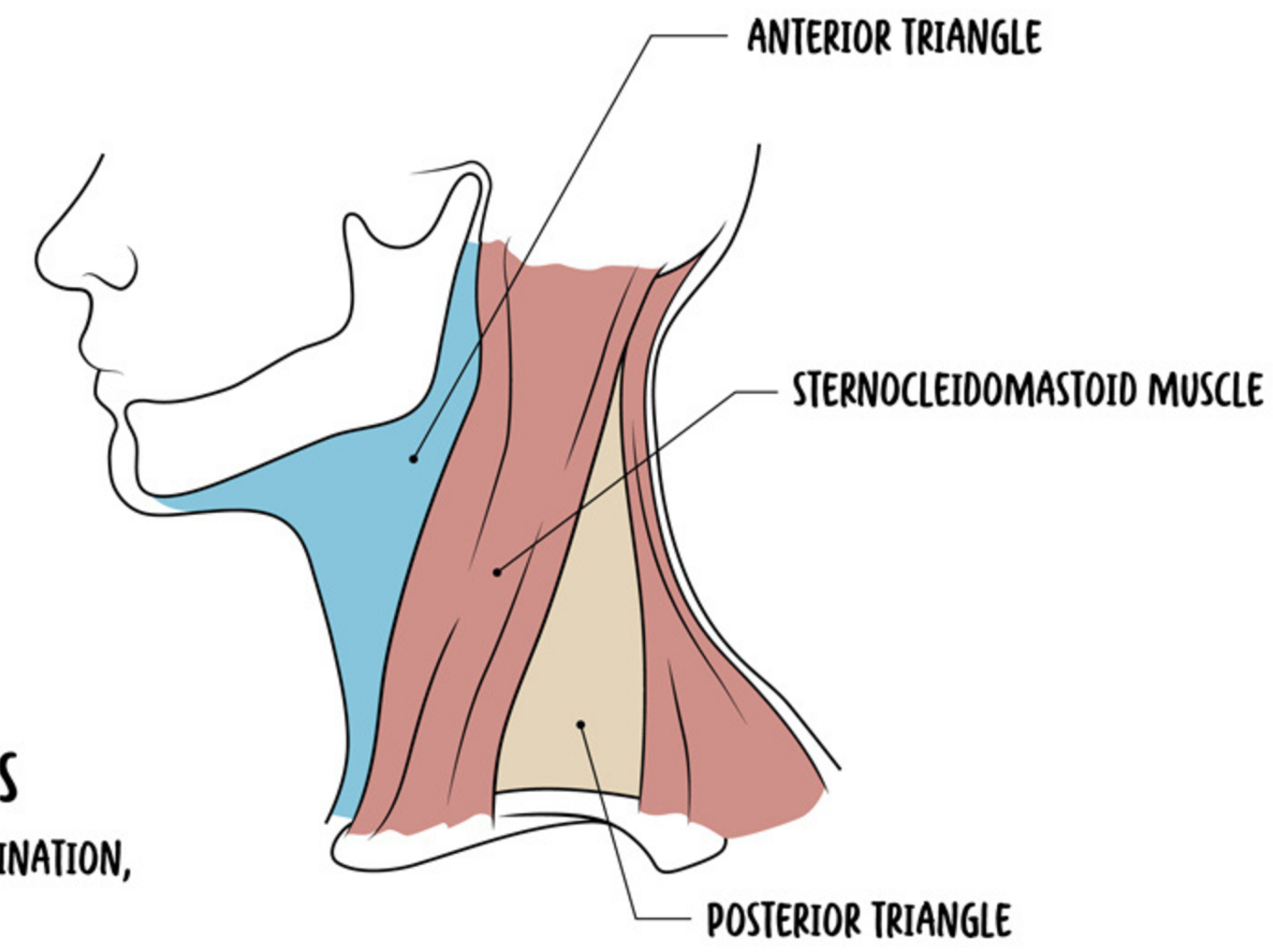

BOUNDARIES OF THE ANTERIOR TRIANGLE



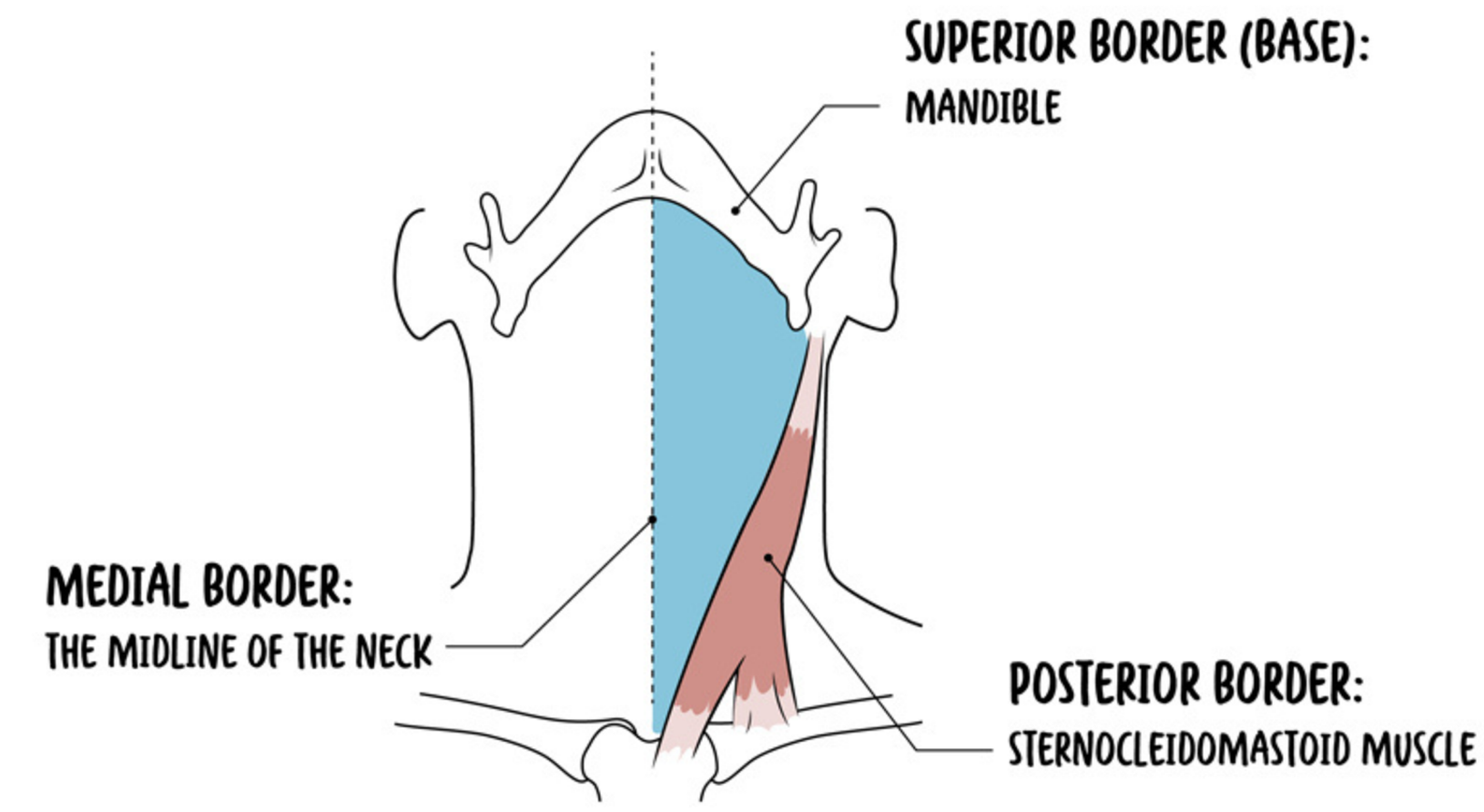

BOUNDARIES OF THE ANTERIOR TRIANGLE



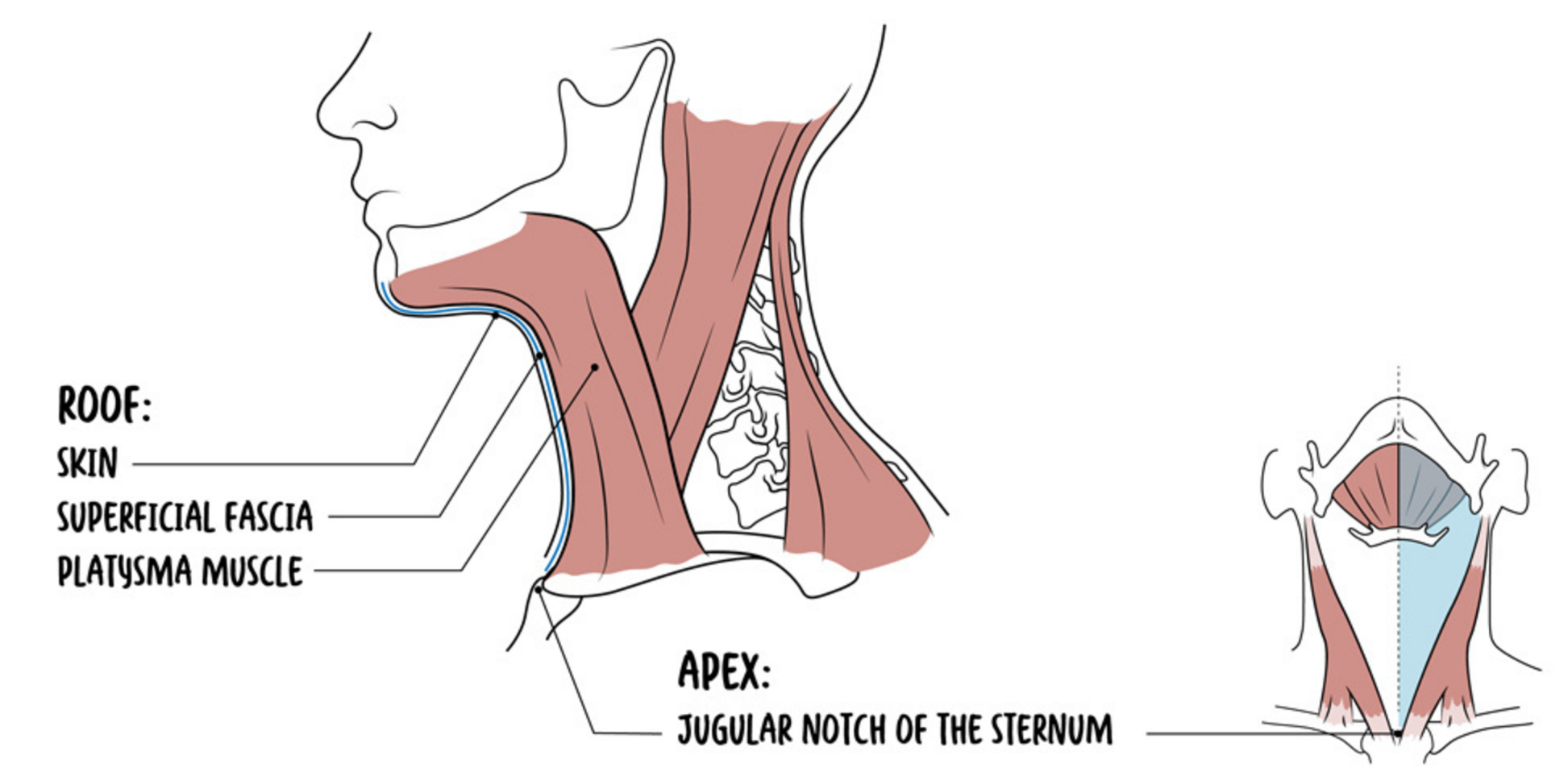

BOUNDARIES OF THE ANTERIOR TRIANGLE



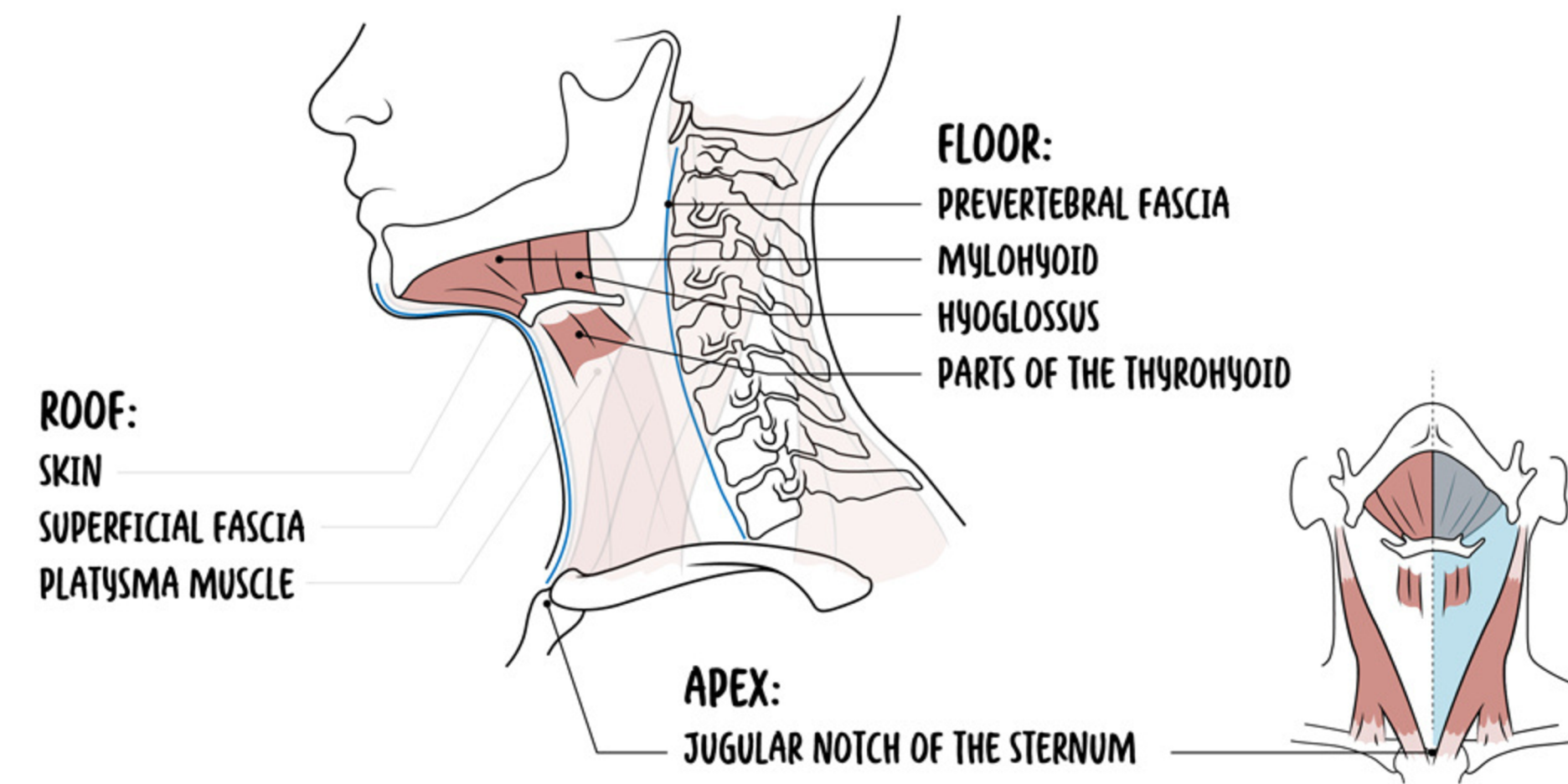

SUBDIVISIONS OF THE ANTERIOR TRIANGLE



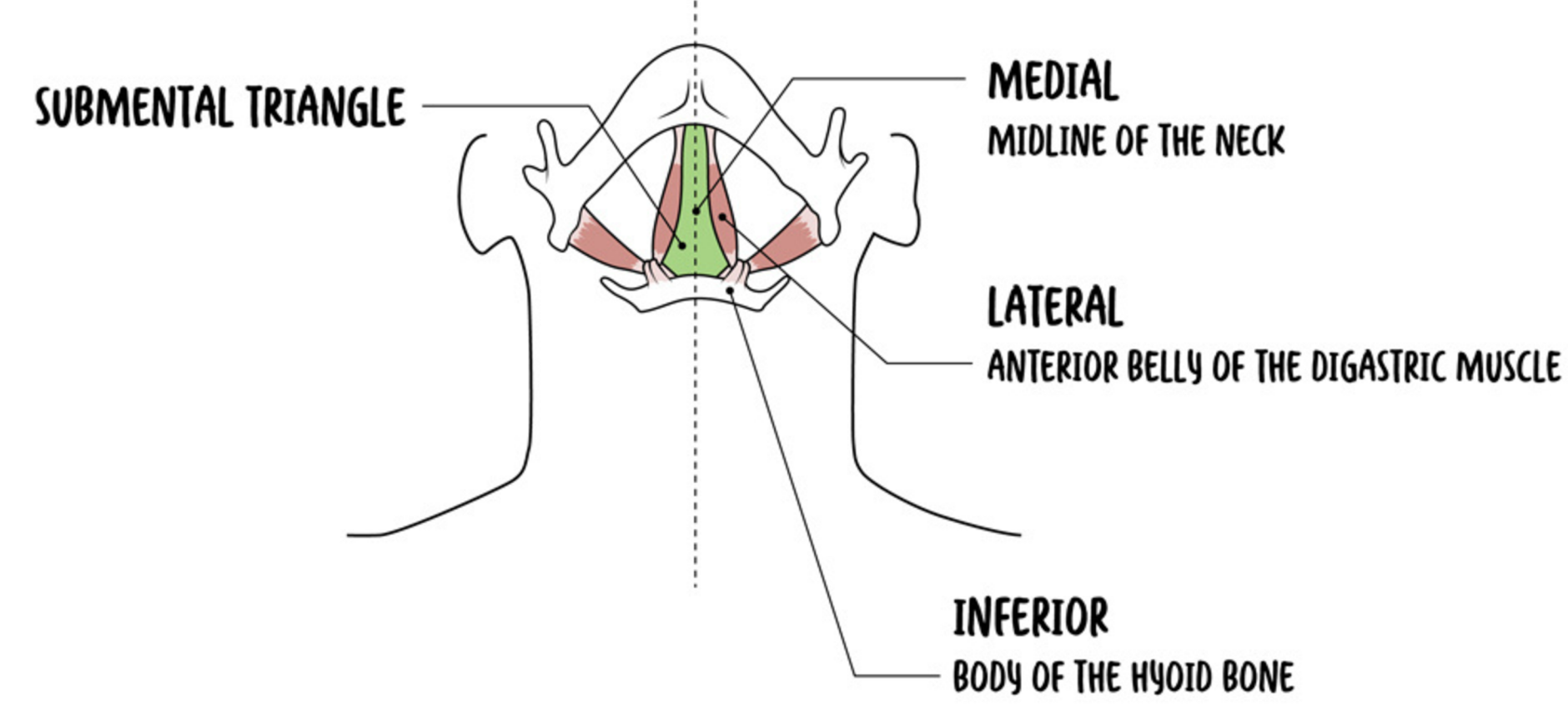

SUBDIVISIONS OF THE ANTERIOR TRIANGLE



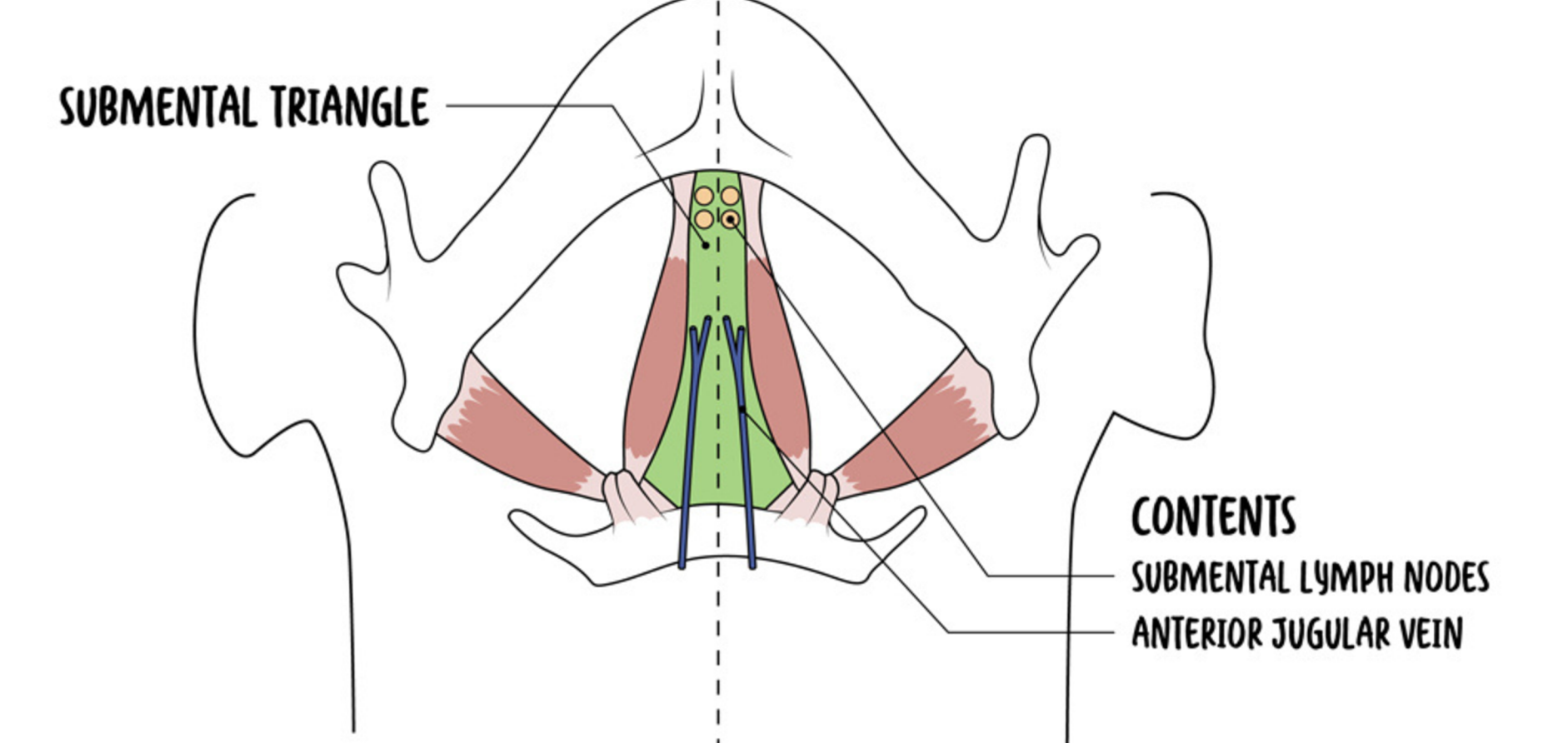

SUBDIVISIONS OF THE ANTERIOR TRIANGLE



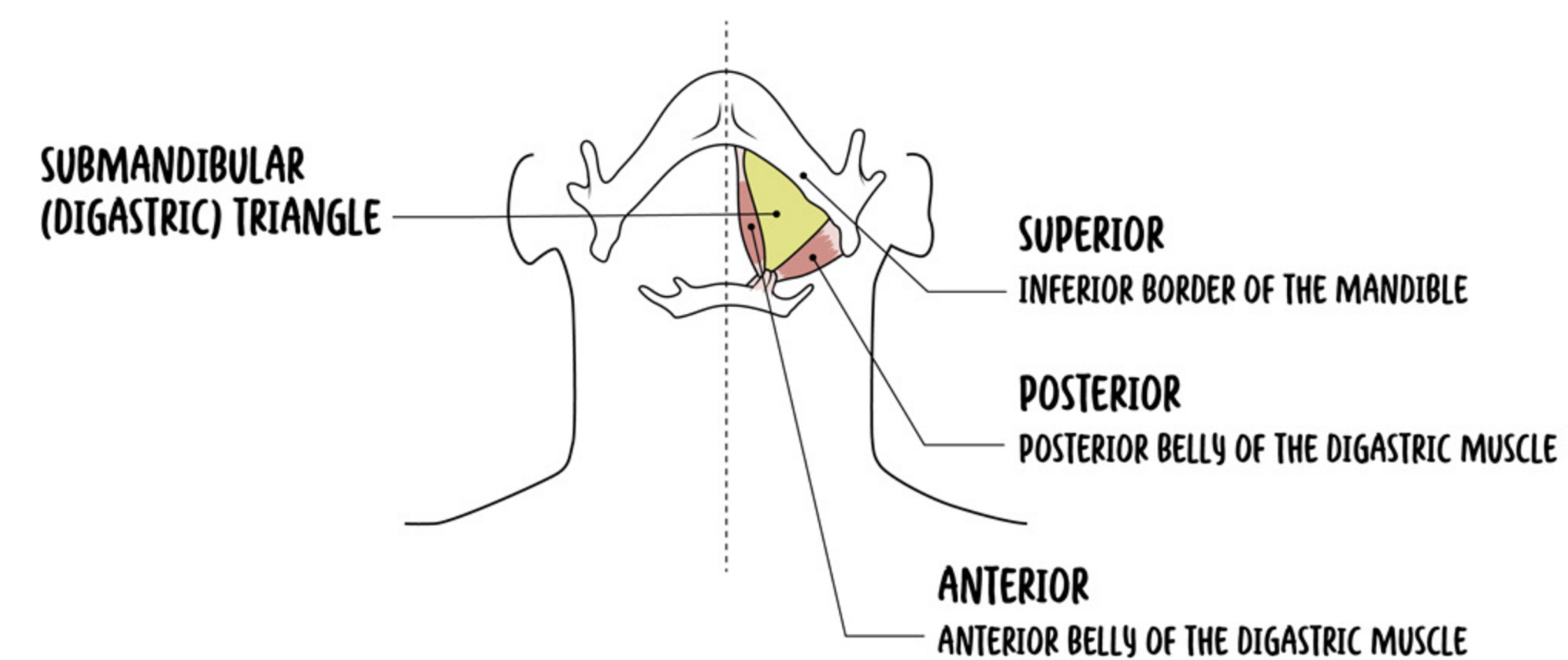

SUBDIVISIONS OF THE ANTERIOR TRIANGLE

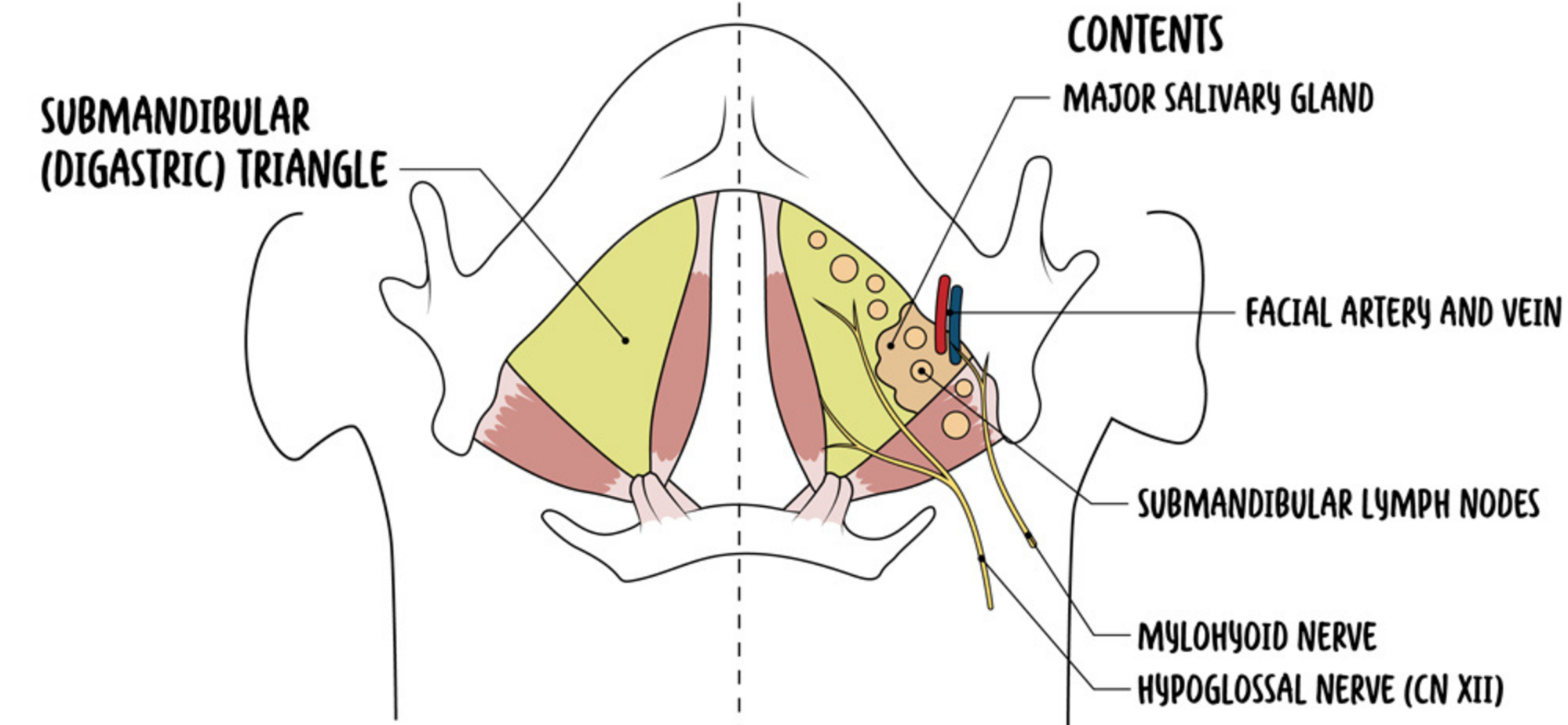

SUBDIVISIONS OF THE ANTERIOR TRIANGLE

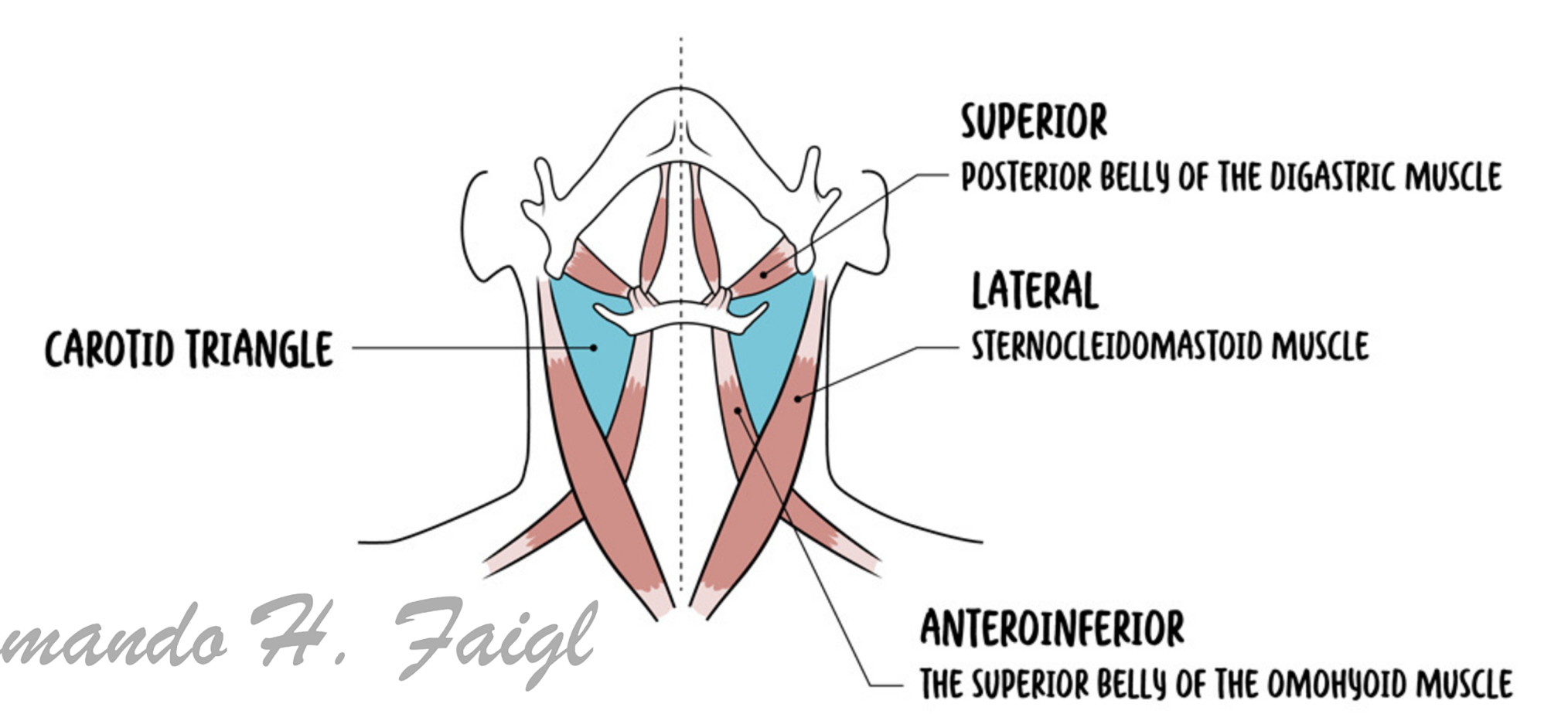

Armando H. Faigl

SUBDIVISIONS
OF THE ANTERIOR TRIANGLE



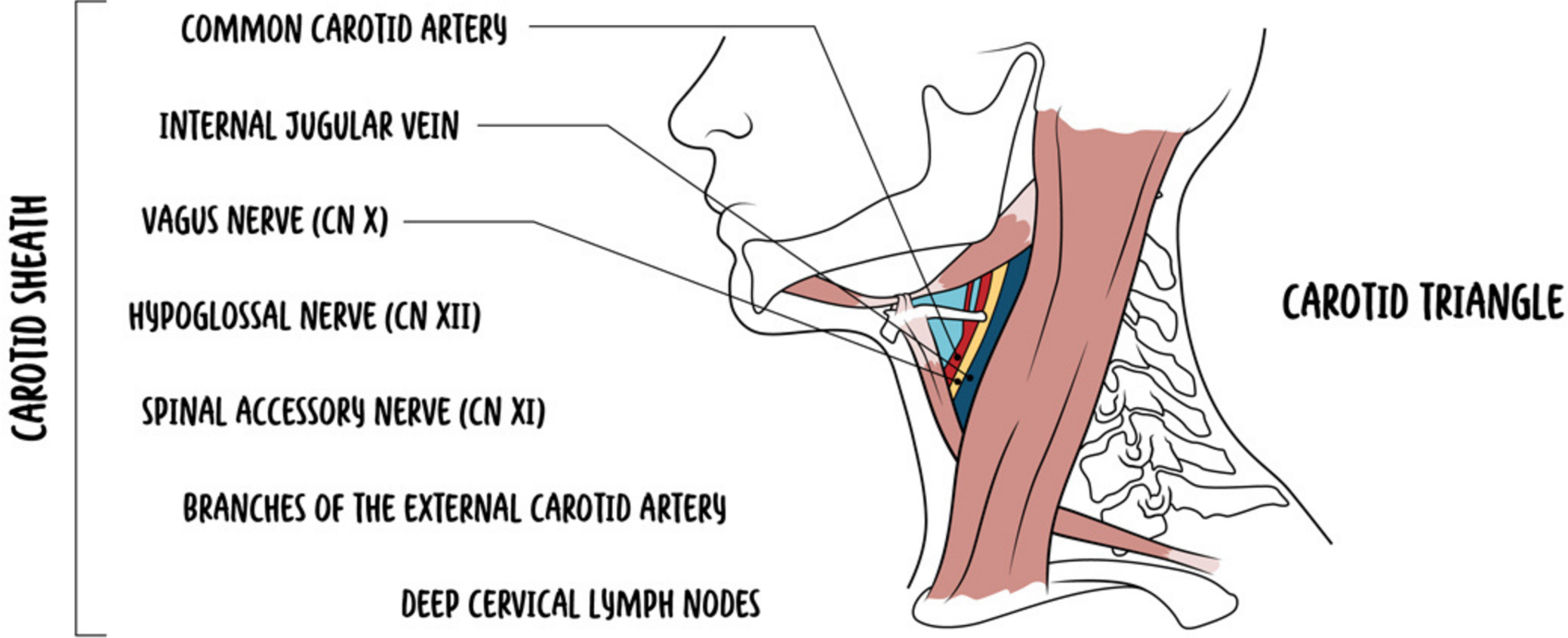

SUBDIVISIONS
OF THE ANTERIOR TRIANGLE



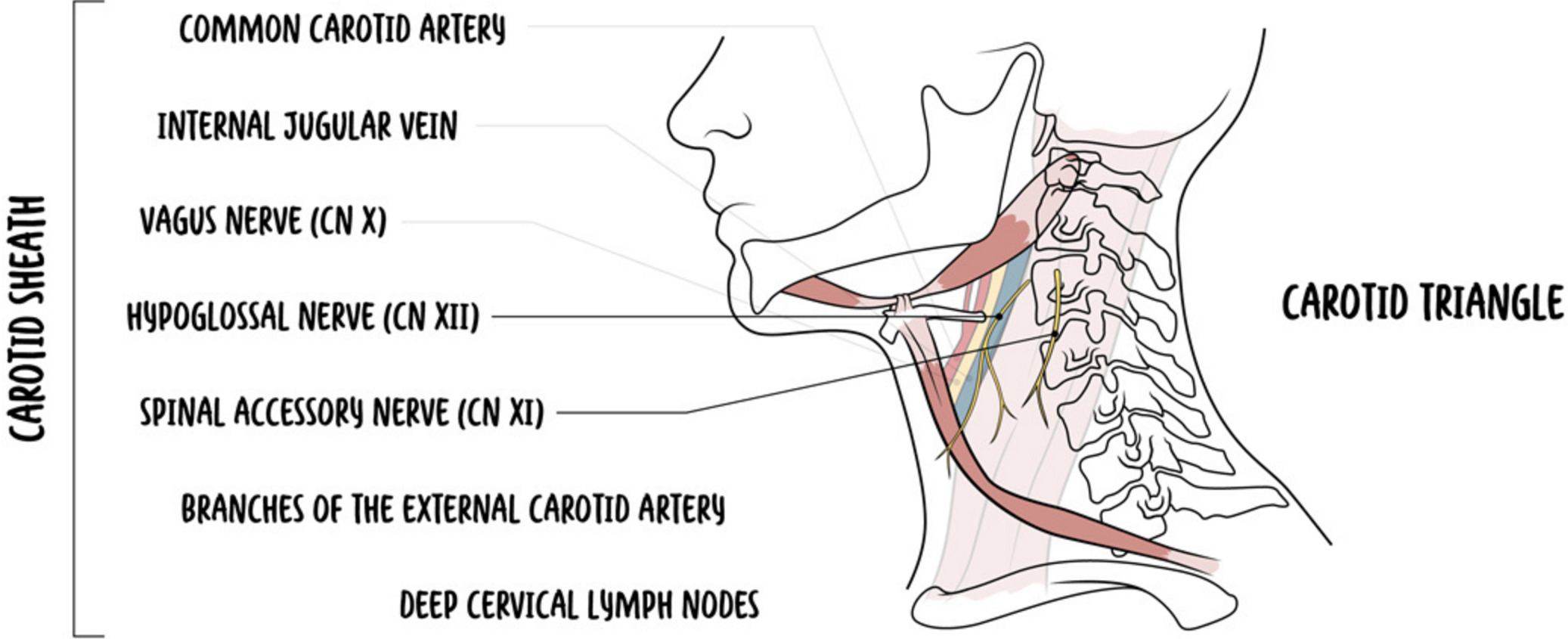

SUBDIVISIONS
OF THE ANTERIOR TRIANGLE



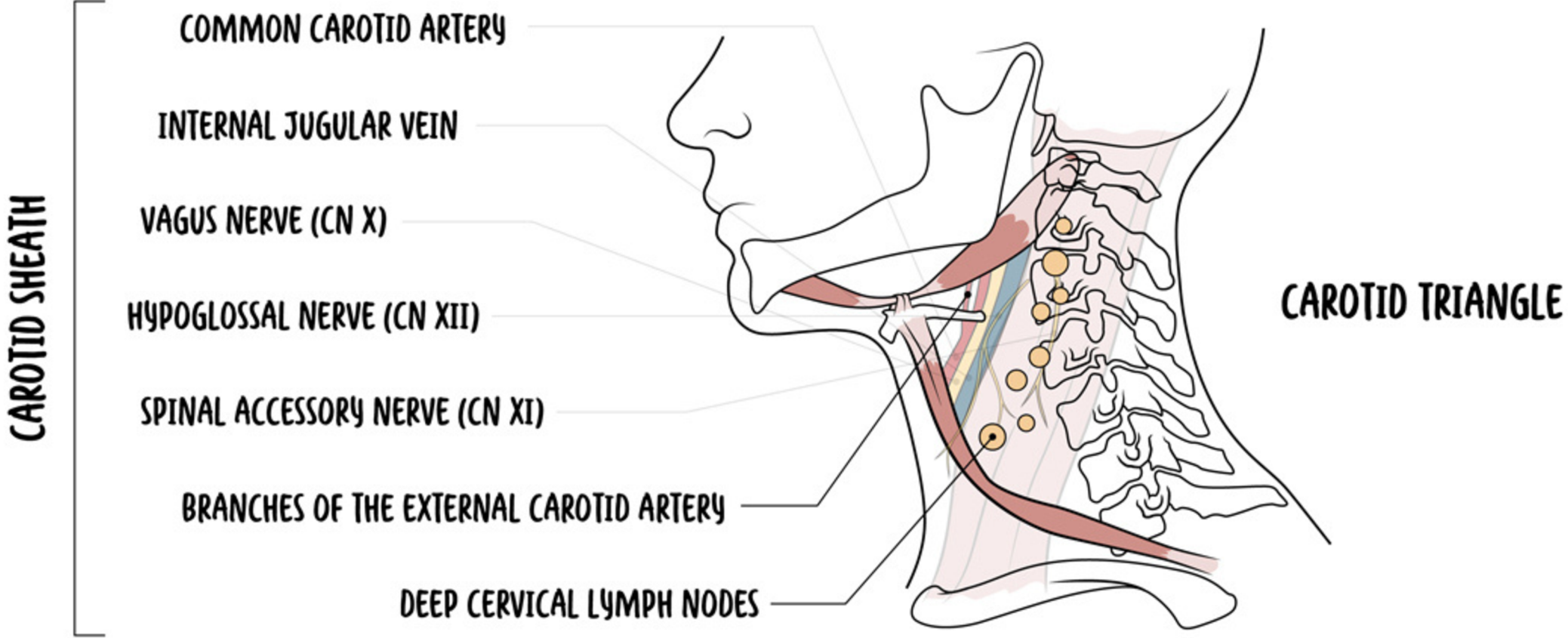

SUBDIVISIONS
OF THE ANTERIOR TRIANGLE



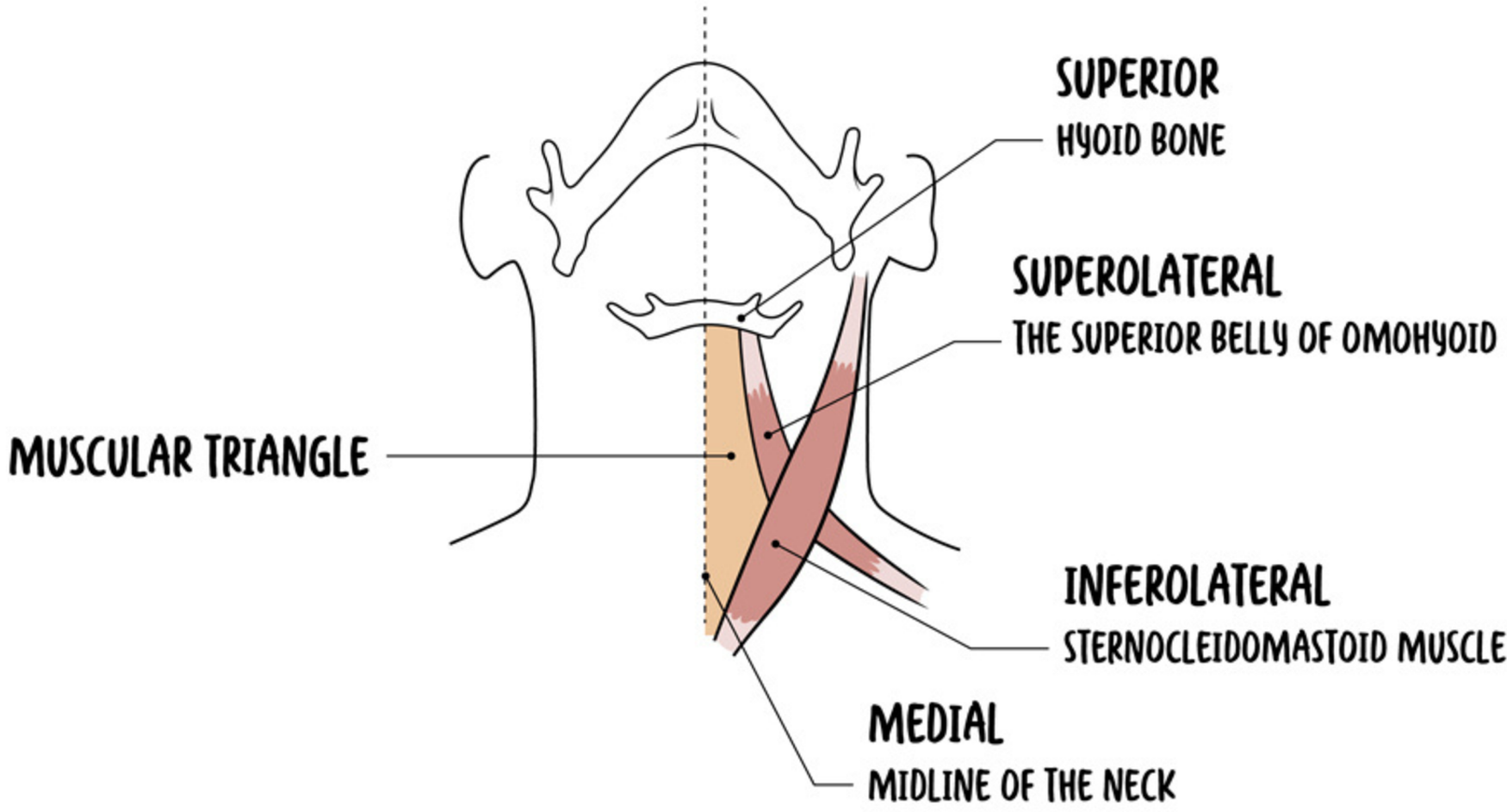

SUBDIVISIONS
OF THE ANTERIOR TRIANGLE



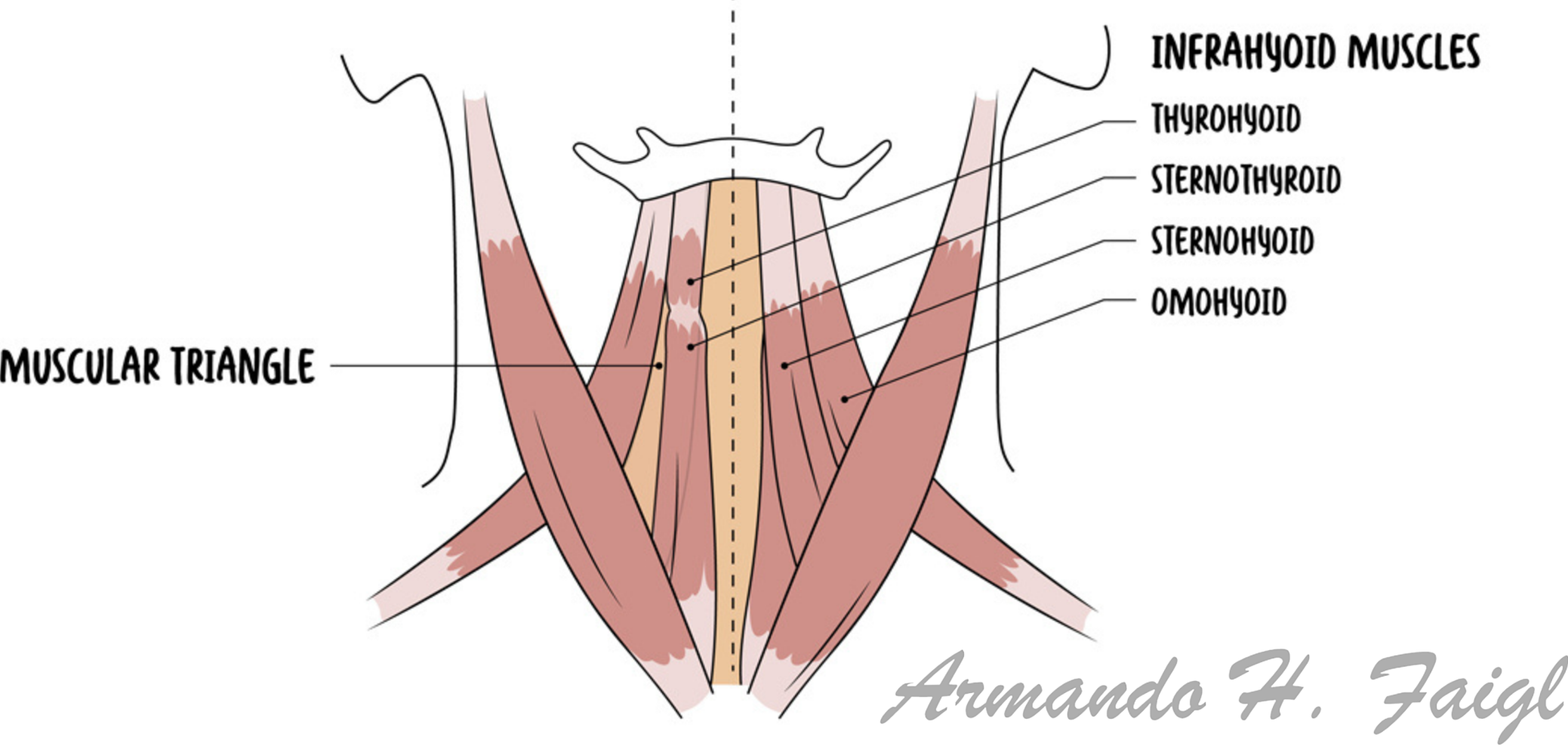

SUBDIVISIONS
OF THE ANTERIOR TRIANGLE

