

NECK

CONTAINING

BLOOD VESSELS, NERVES,
MUSCLES, GLANDS,
AND LYMPH NODES

TRIANGULAR REGIONS

ESSENTIAL FOR CLINICAL EXAMINATION,
SURGICAL PROCEDURES



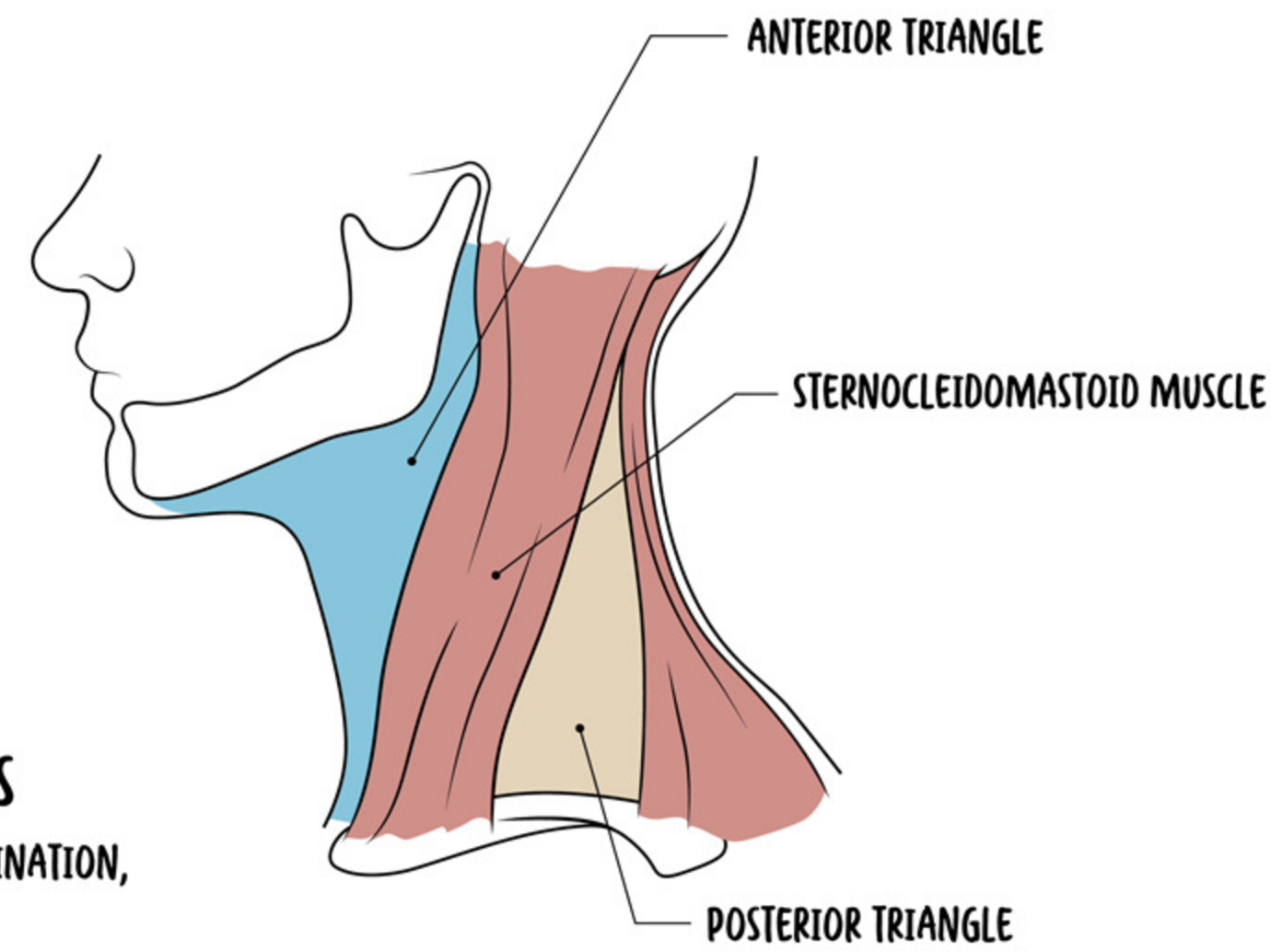

BORDERS OF THE POSTERIOR TRIANGLE



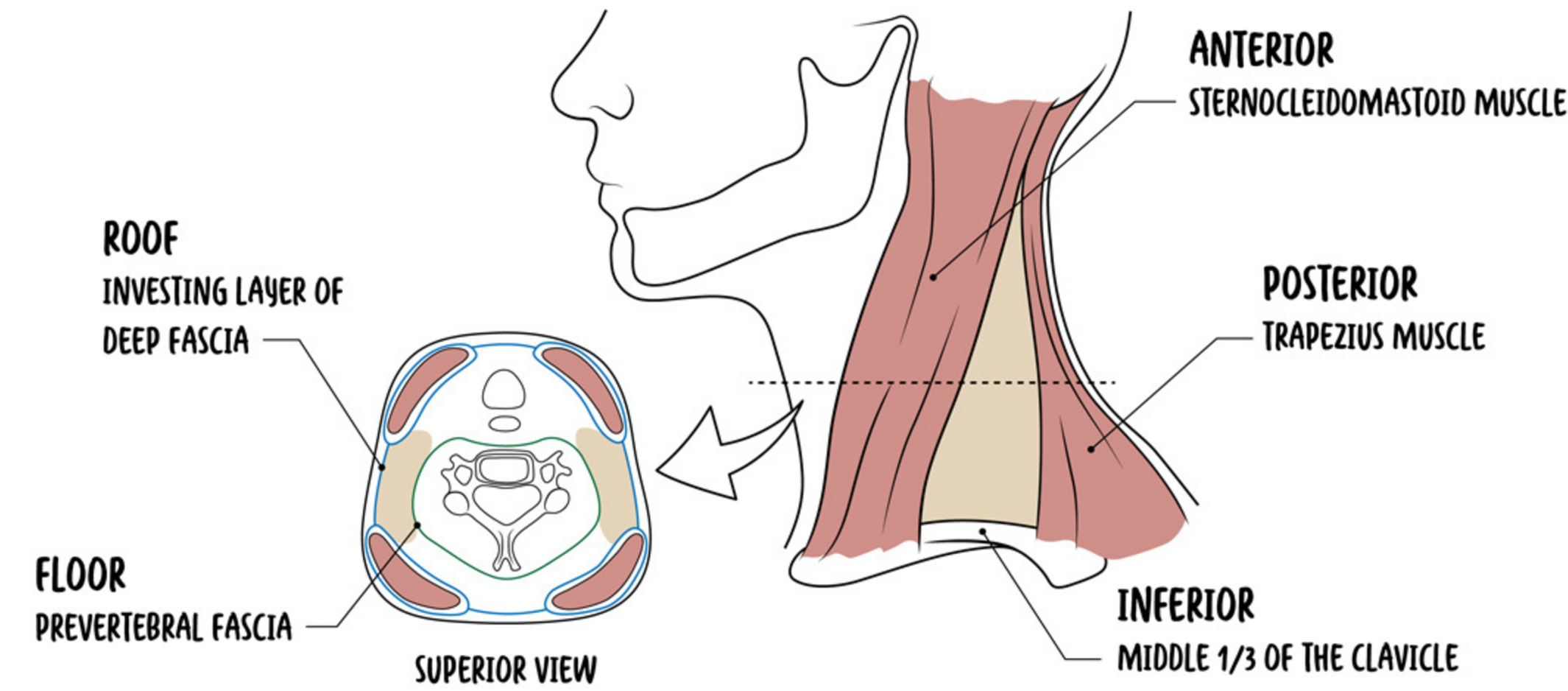

BORDERS OF THE POSTERIOR TRIANGLE



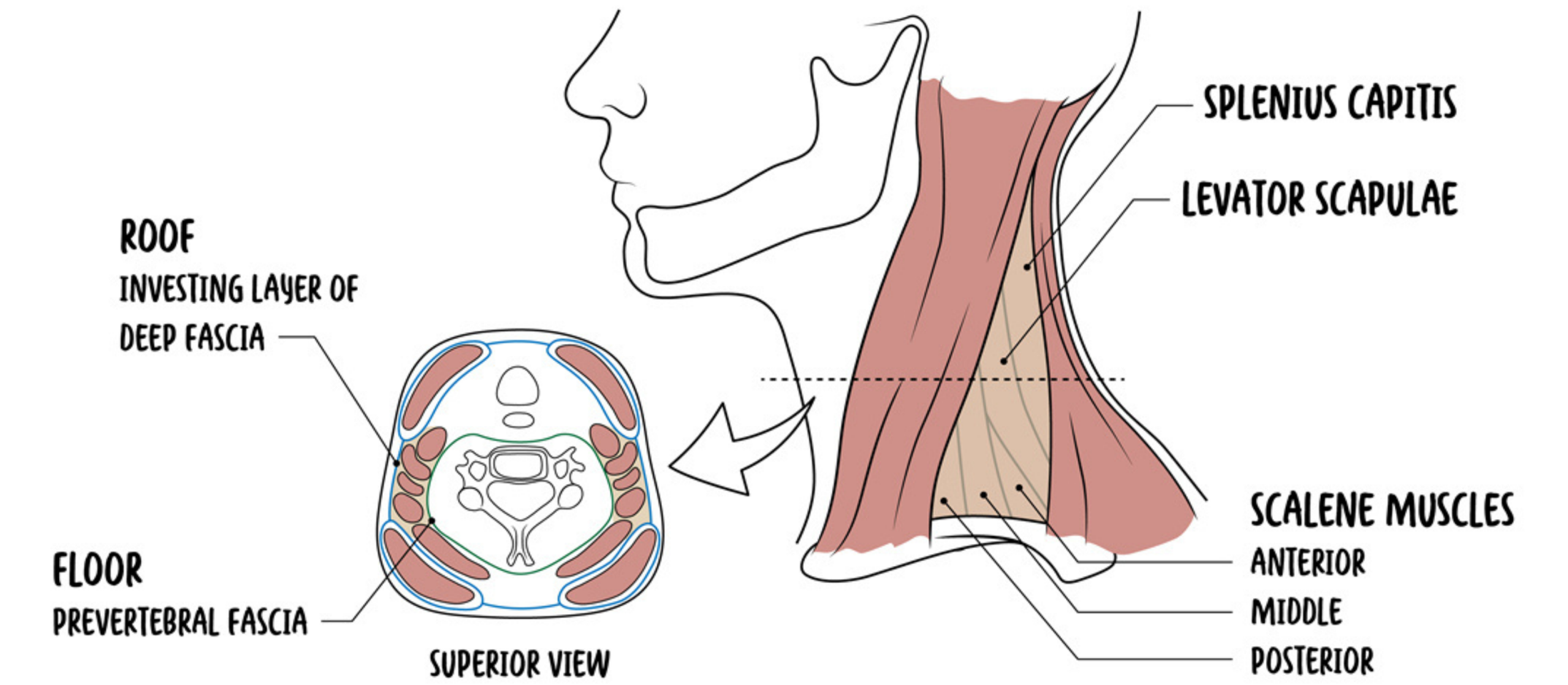

SUBDIVISIONS OF THE POSTERIOR TRIANGLE



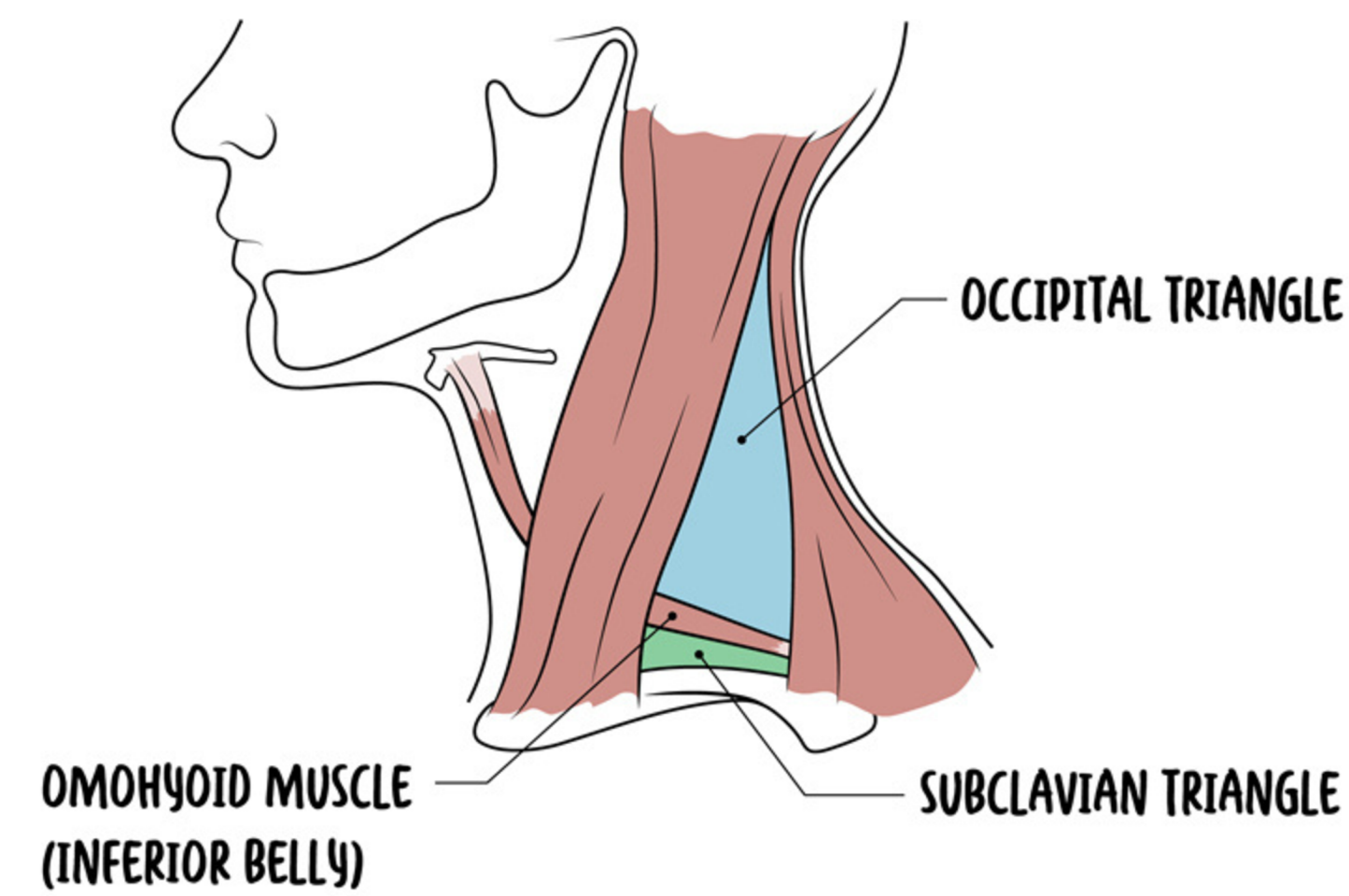

SUBDIVISIONS OF THE POSTERIOR TRIANGLE



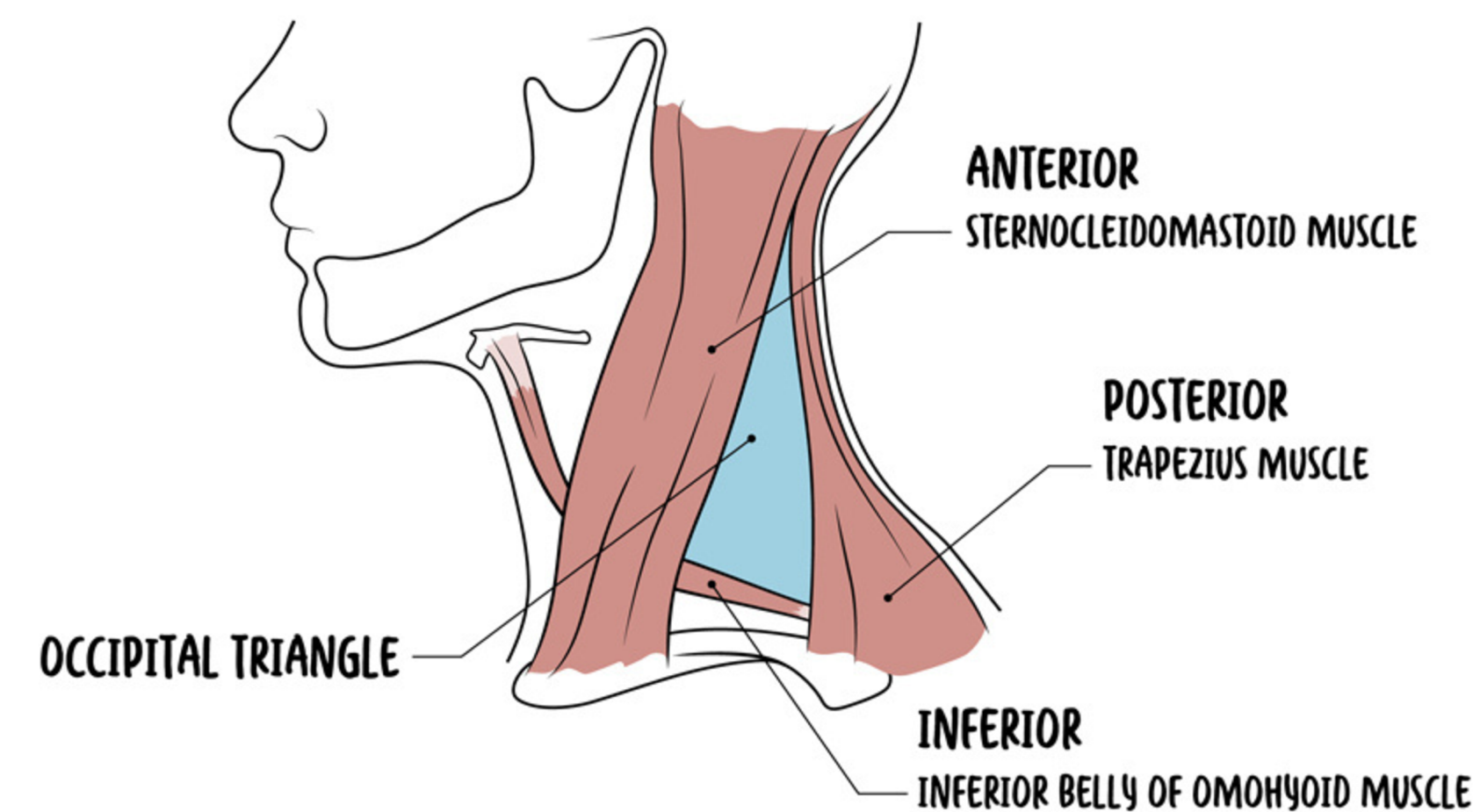

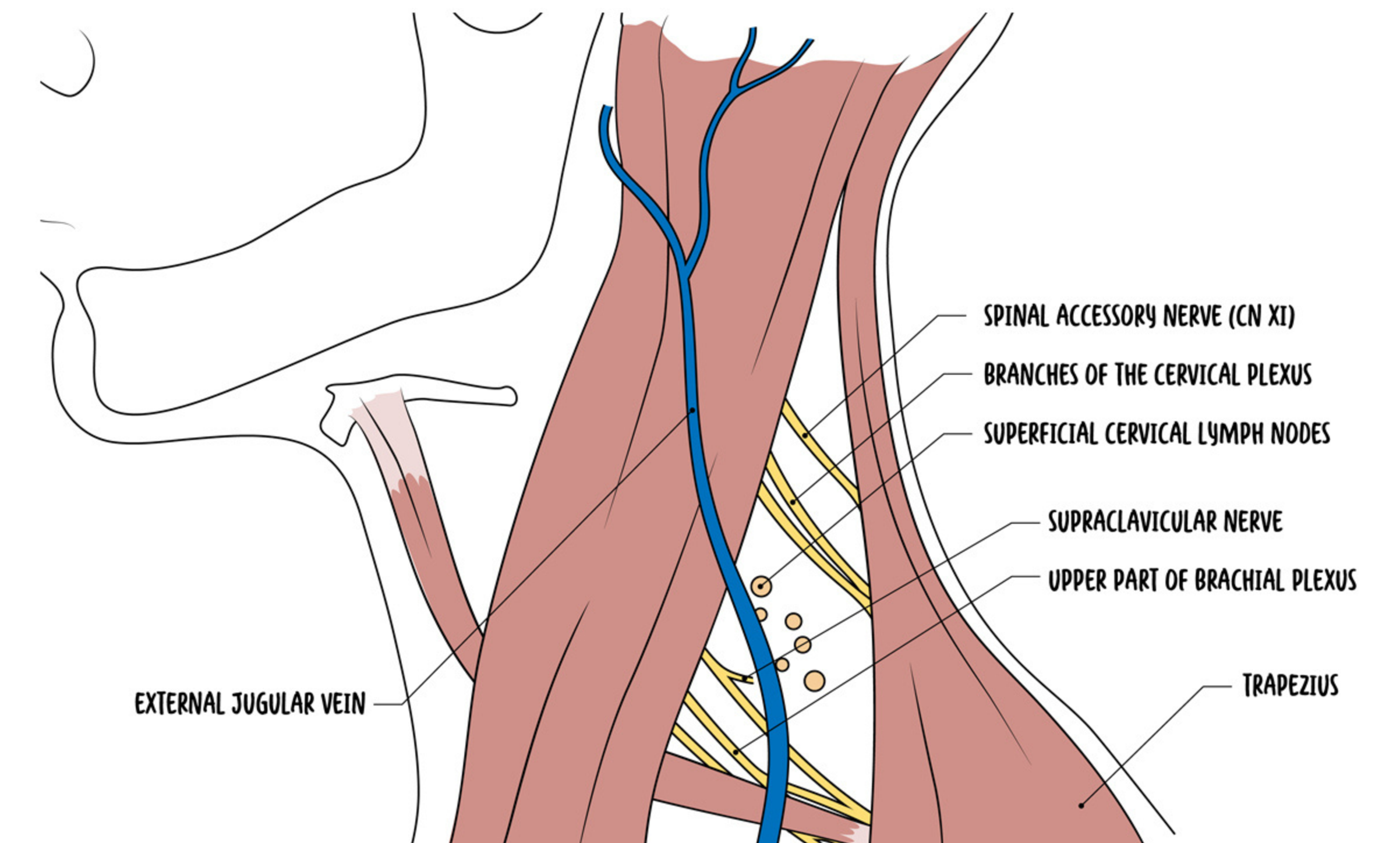

CLINICAL RELEVANCE



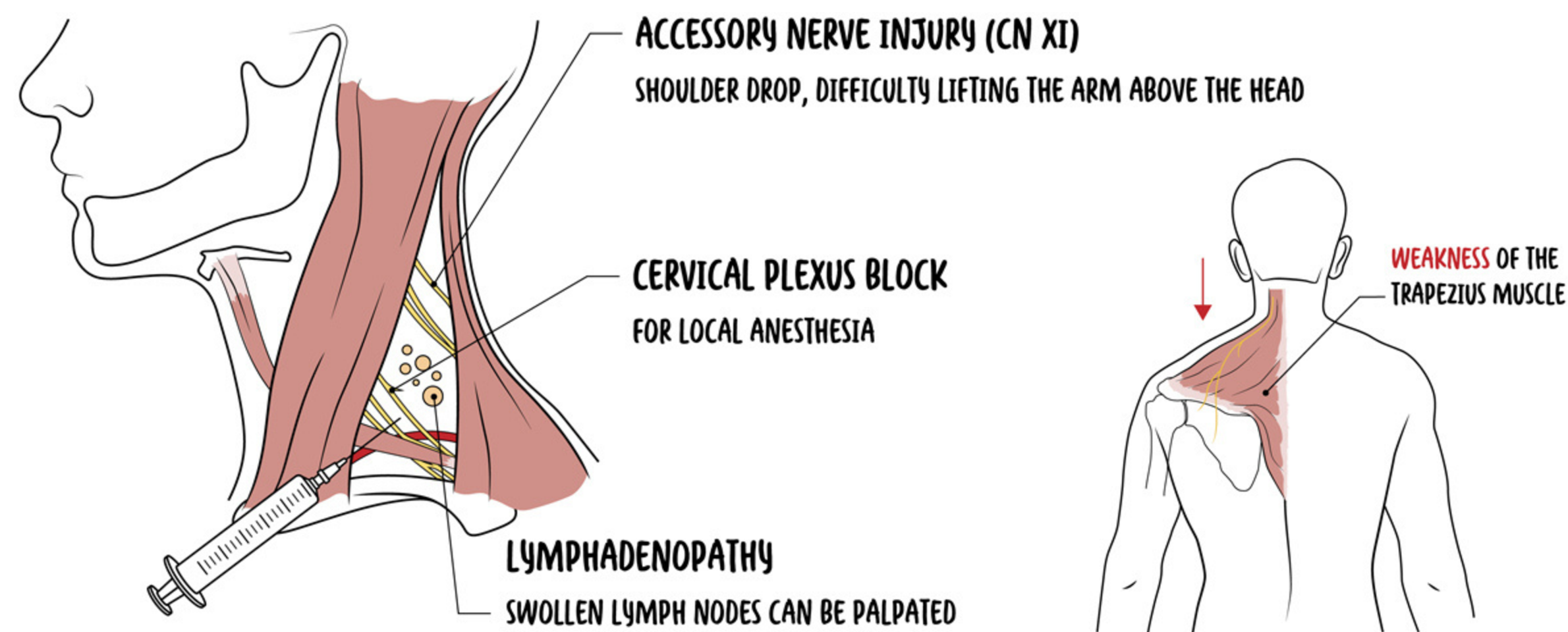

SUBDIVISIONS OF THE POSTERIOR TRIANGLE



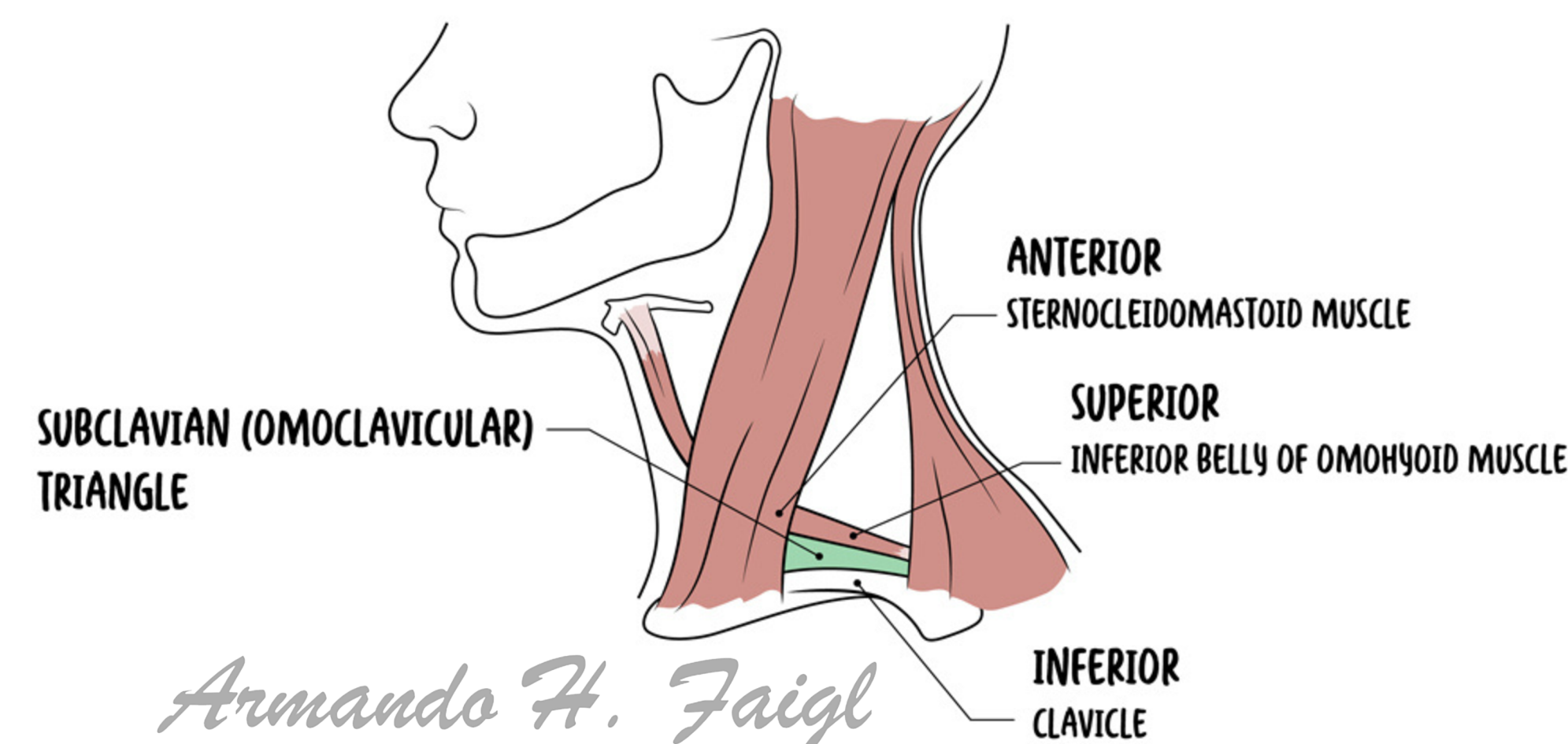

SUBDIVISIONS OF THE POSTERIOR TRIANGLE



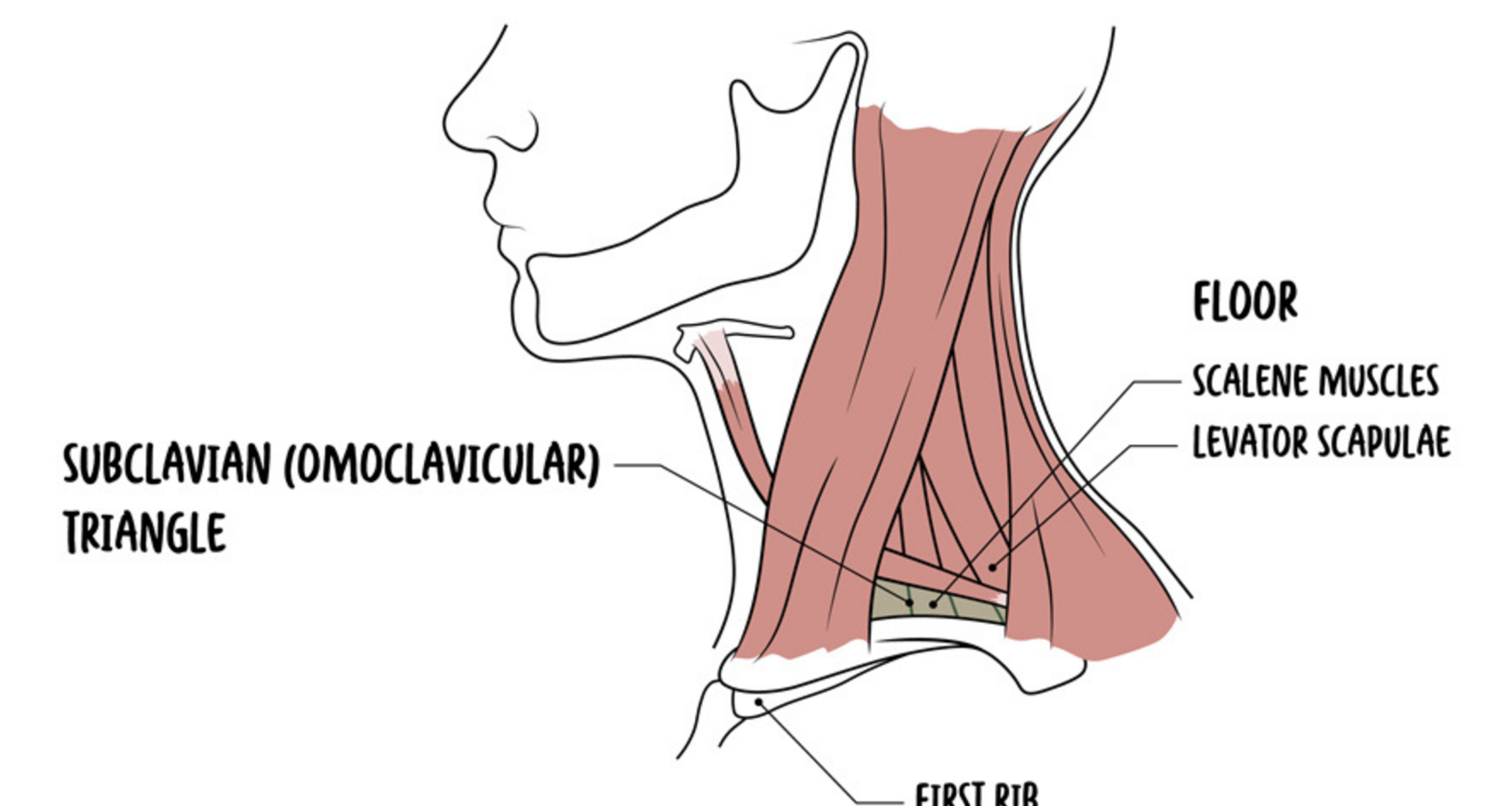

Armando H. Faigl

